Ferras Zeni, MD) Foot & Ankle Orthopedic Surgeon / Limb Lengthening & Deformity Correction

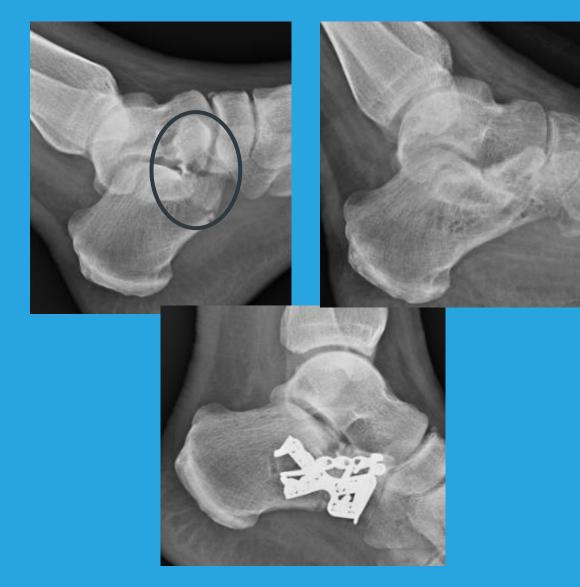

Atypical fracture of the anterior process of the calcaneus (circle) requiring plate/screw fixation and subsequent plate removal (far right). Length of the calcaneus was restored.